

CFEH Facebook Case #82

A 53 year old asymptomatic Caucasian presented for examination. What is the likely nature of the lesion in the supero-temporal retina and what would you expect to see on an OCT line scan through this lesion?

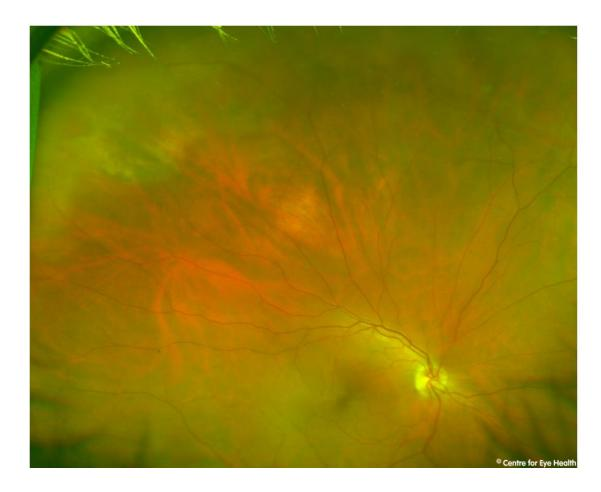

Proudly brought to you by LEARNING VISION



ANSWER

It is an area of lattice degeneration with marked vitreoretinal traction. There is an associated retinoschisis and tractional detachment. The true nature of this lesion can only be appreciated with OCT imaging:

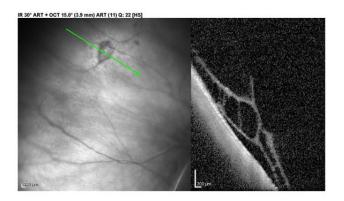

This patient was referred promptly to an ophthalmologist.

A useful chairside reference on peripheral retinal lesions is available to download at:

https://centreforeyehealth.com.au/wpcontent/uploads/2016/09/chairside_reference_peripheral-retina.pdf

