CFEH Facebook Case #72

Can you identify the circular hyper-reflective feature seen on OCT in this patient?



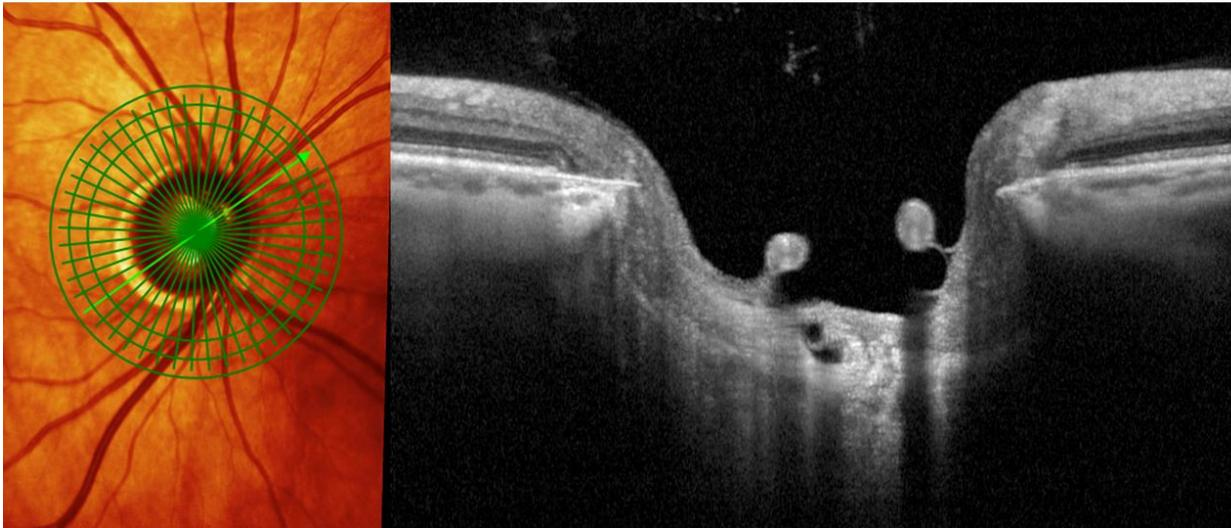

Proudly brought to you by

LEARNING & VISION



Centre for Eye Health



Optometry
NEW SOUTH WALES
AUSTRALIAN CAPITAL TERRITORY

Proudly brought to you by

LEARNING FOR VISION



Centre for Eye Health



Optometry

NEW SOUTH WALES
AUSTRALIAN CAPITAL TERRITORY

ANSWER

The circular hyper-reflective lesion is actually one of the main retinal vessels traversing the optic cup.